

Оперативная техника - робот- ассистированная простатэктомия



Подготовил студент 1.5.04 группы
Медников Иван

Da Vinci Surgical System

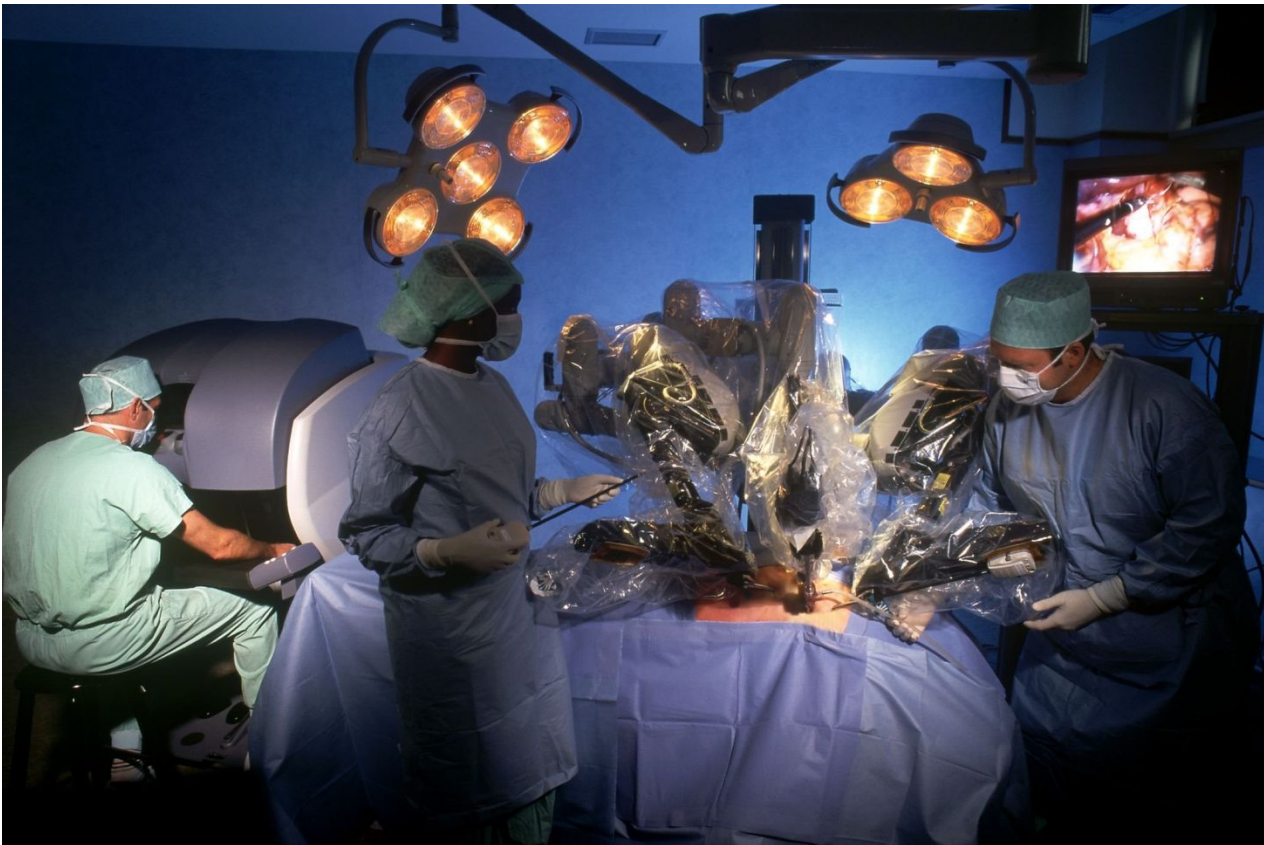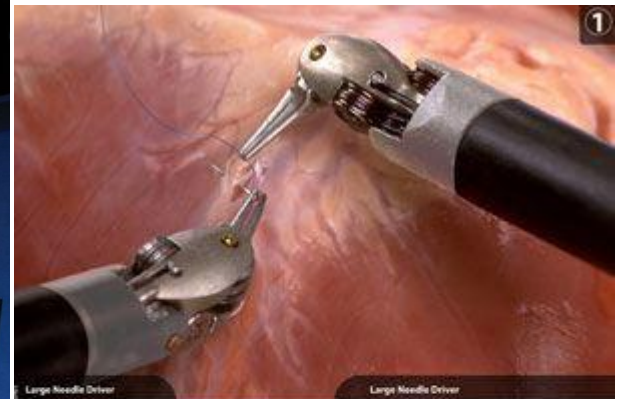

Abdominal Access, Insufflation, and Trocar Placement

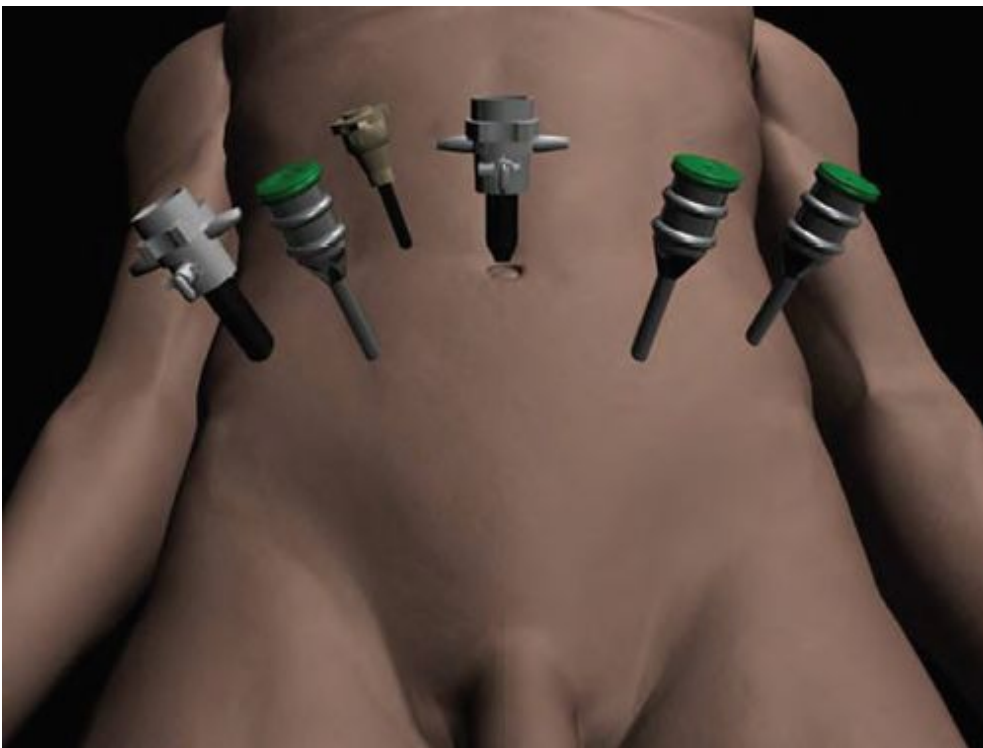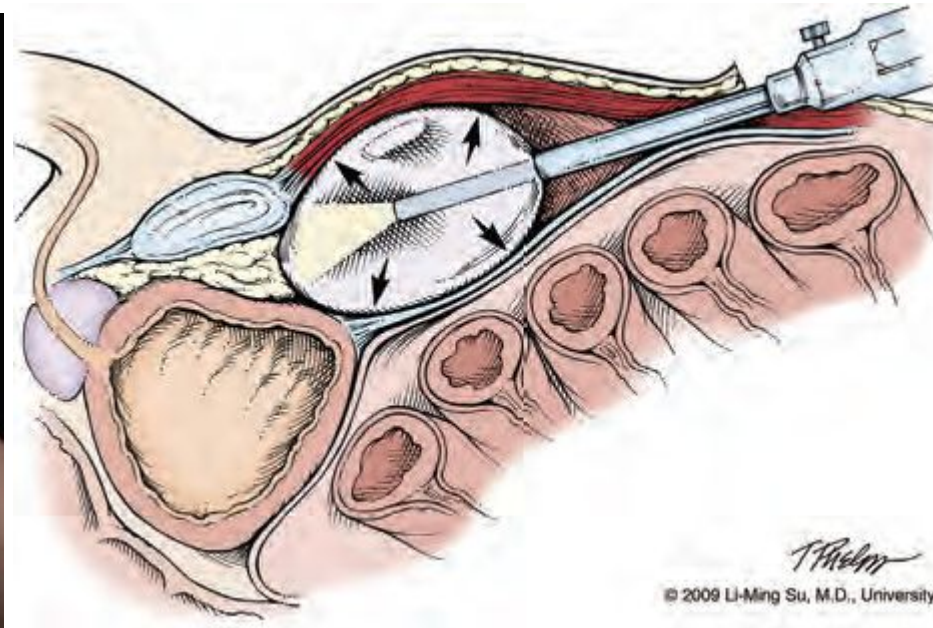

Developing the Space of Retzius

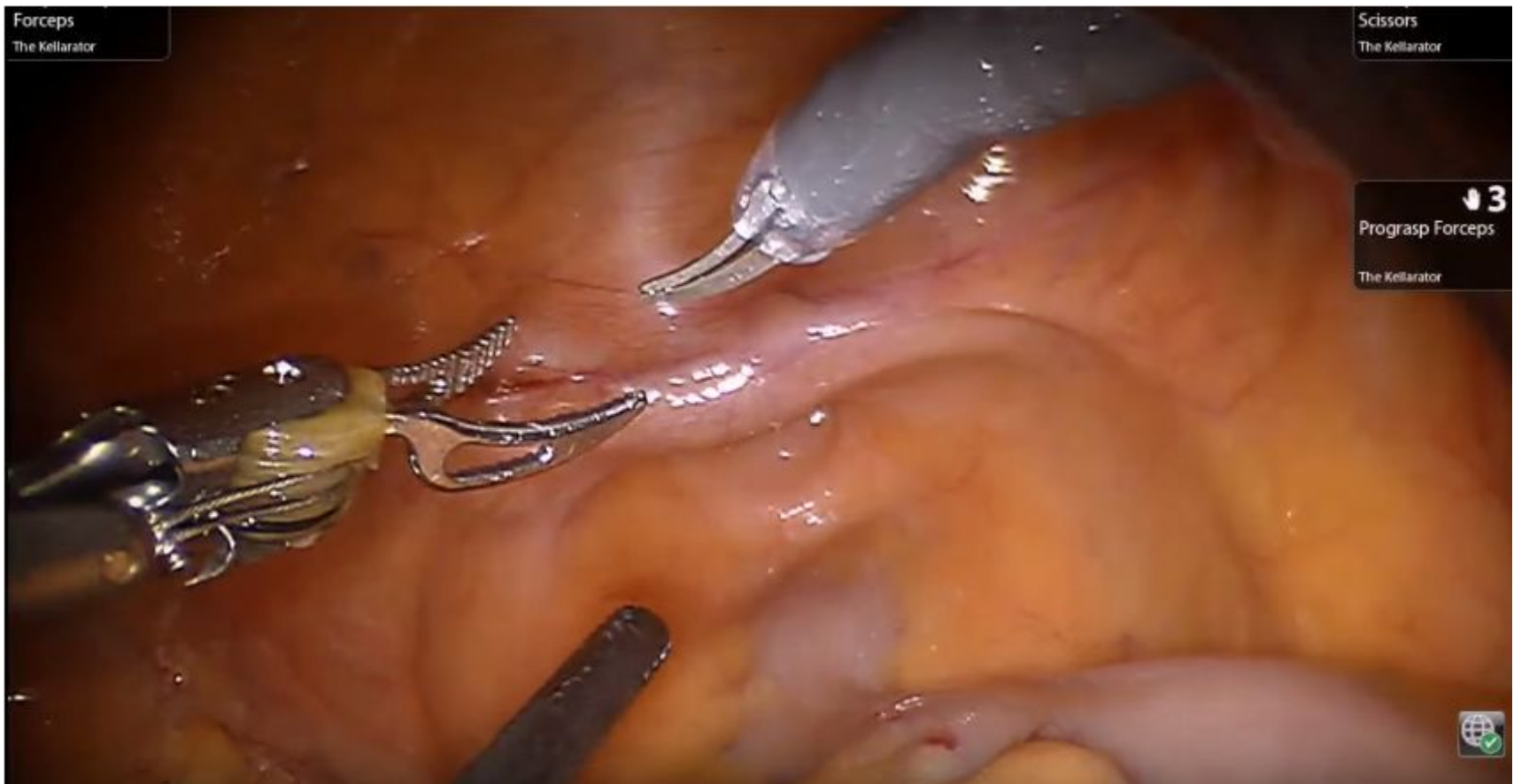

Developing the Space of Retzius

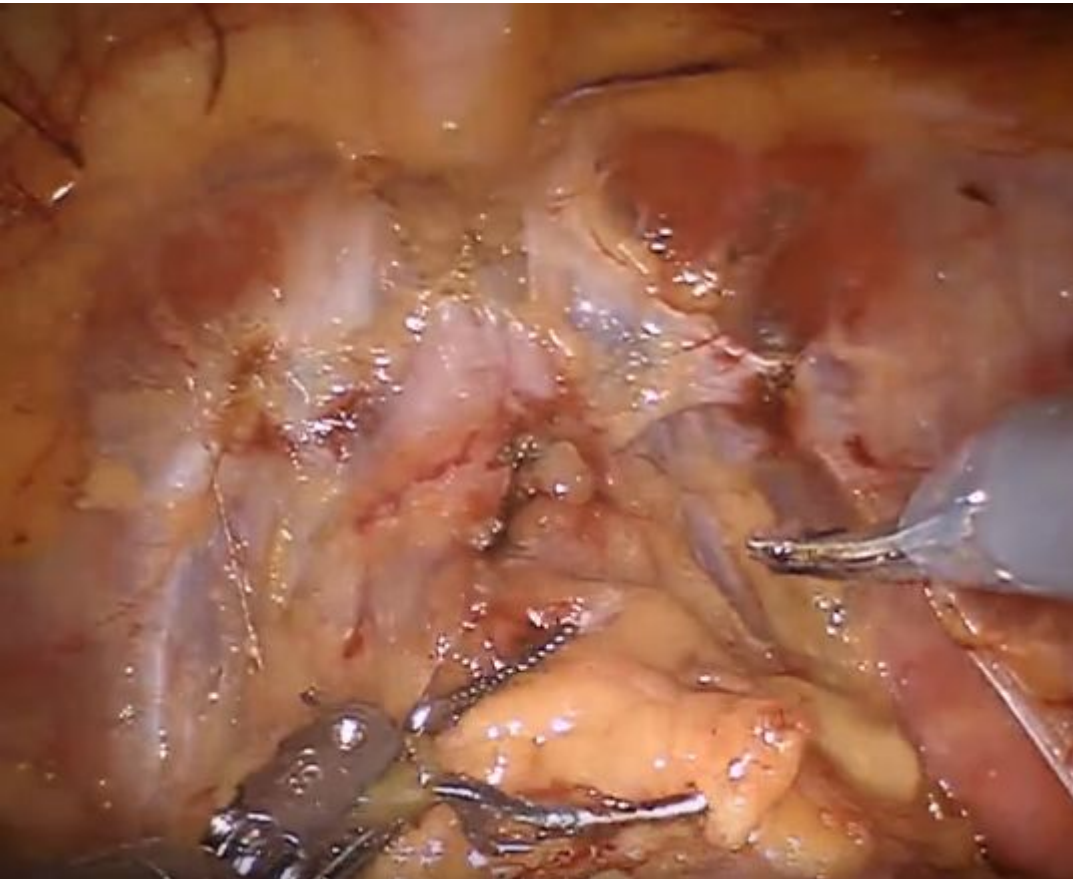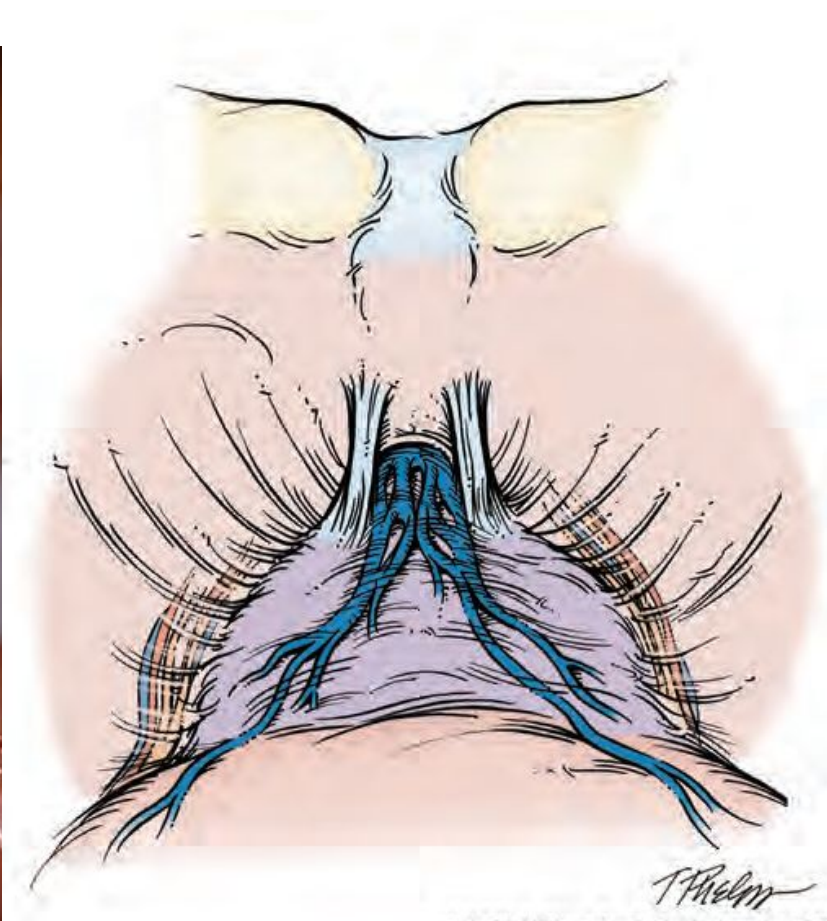

Developing the Space of Retzius

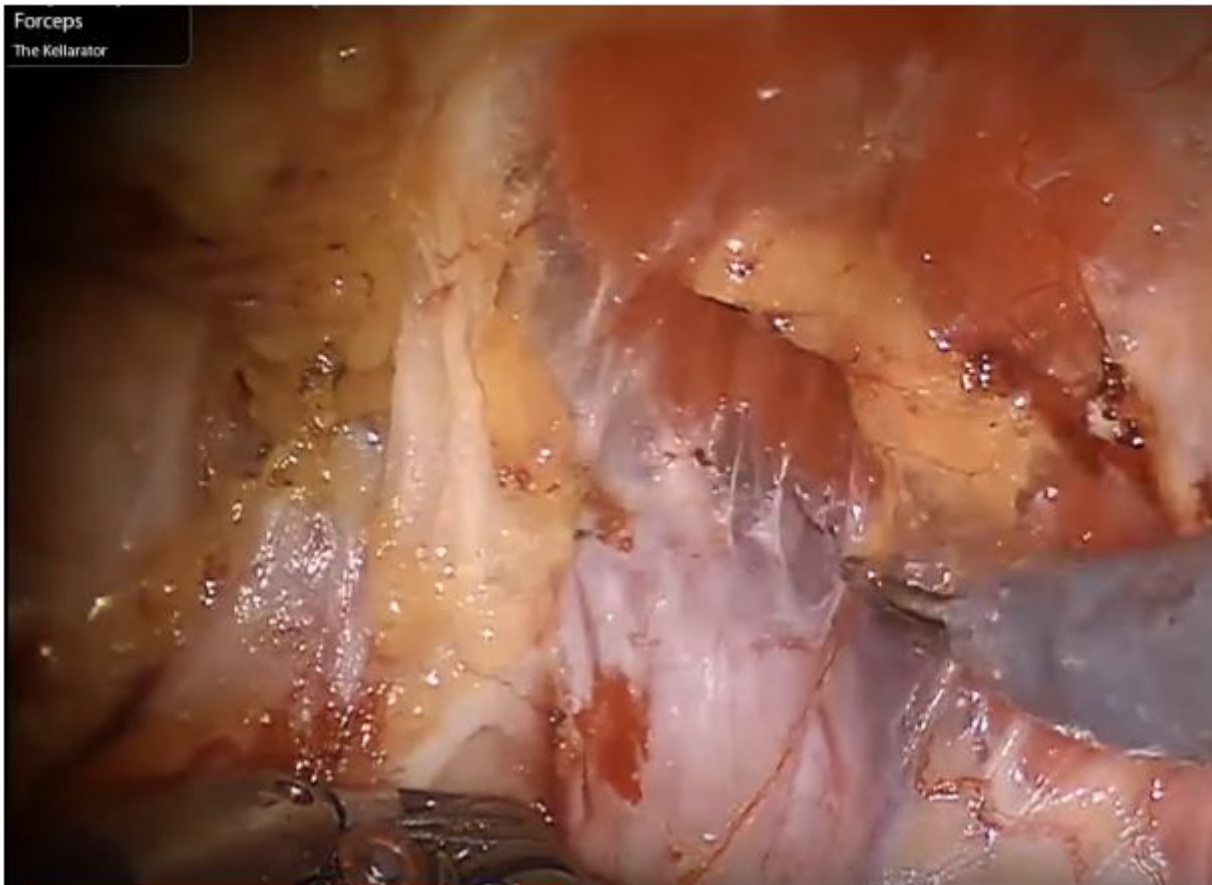

Ligation of the Deep Dorsal Venous Complex

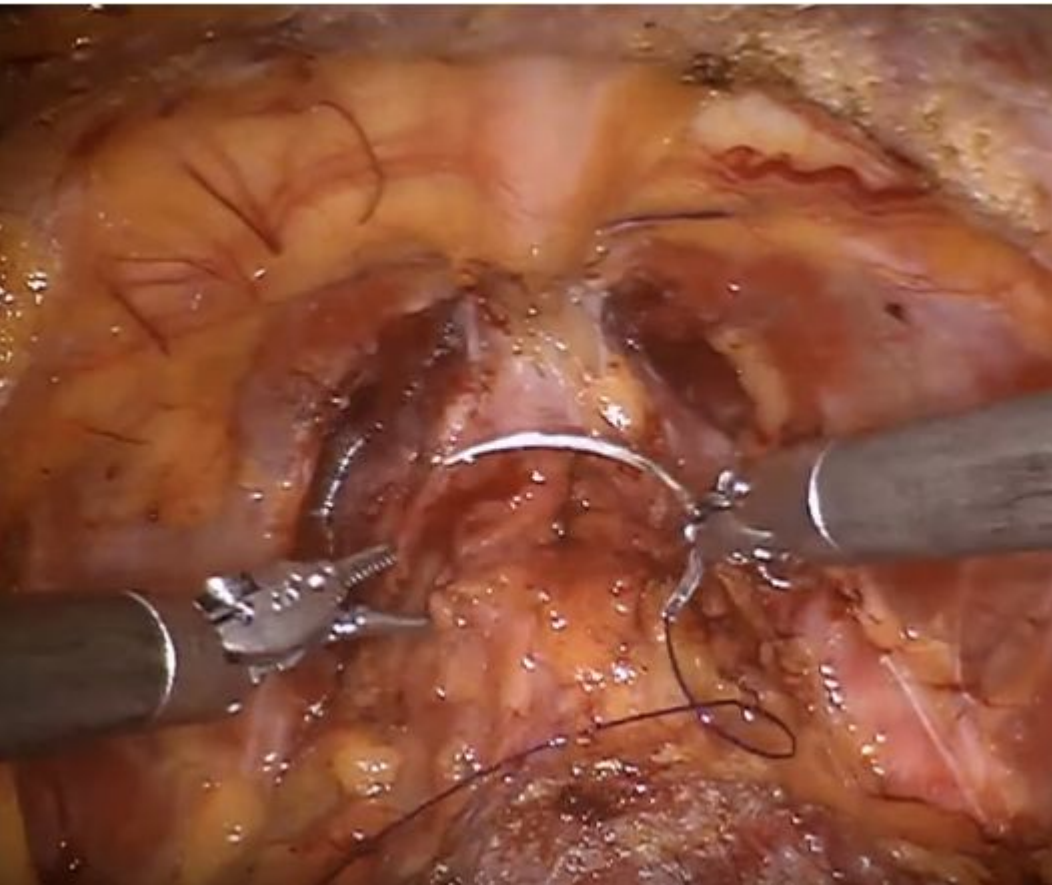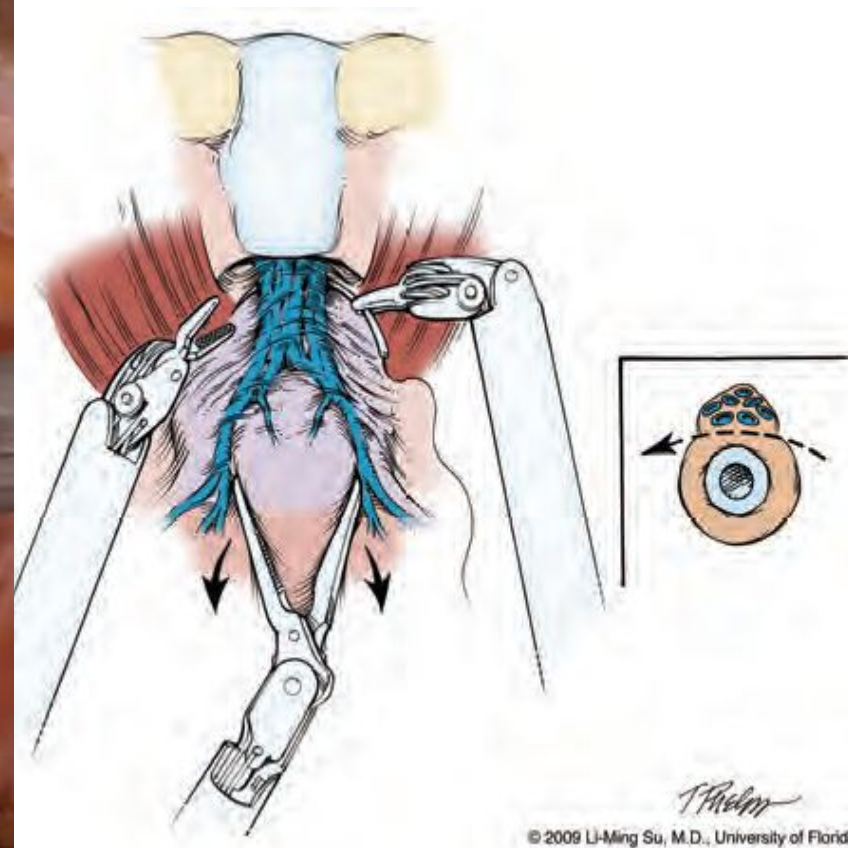

Bladder Neck Identification and Transection

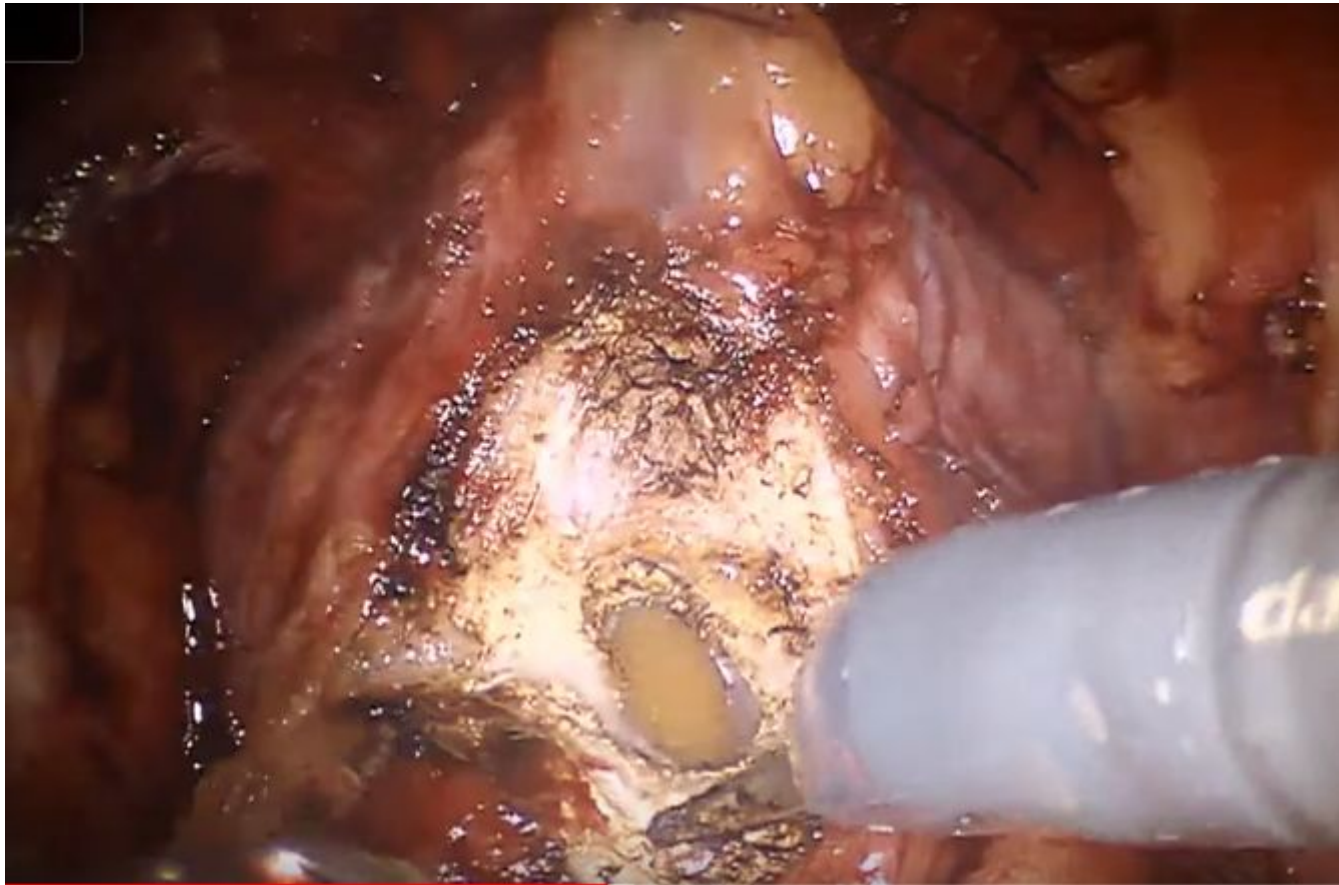

Bladder Neck Identification and Transection

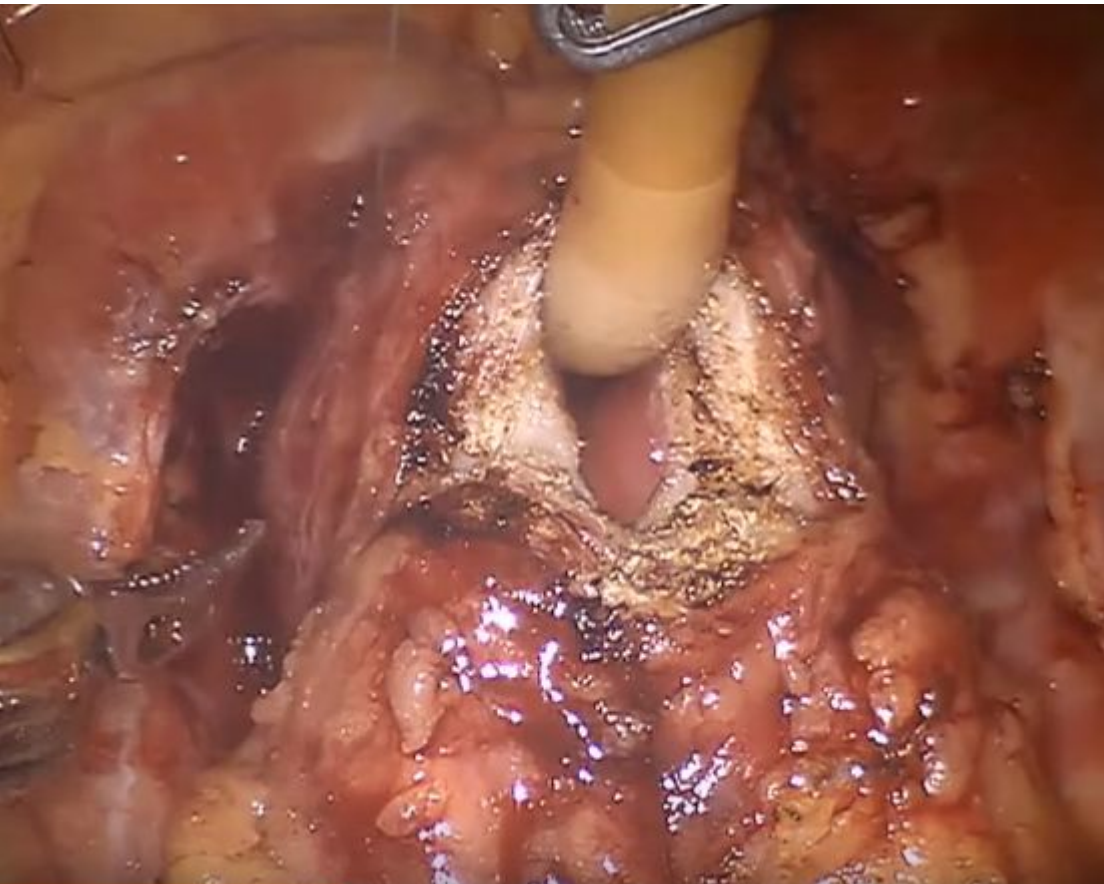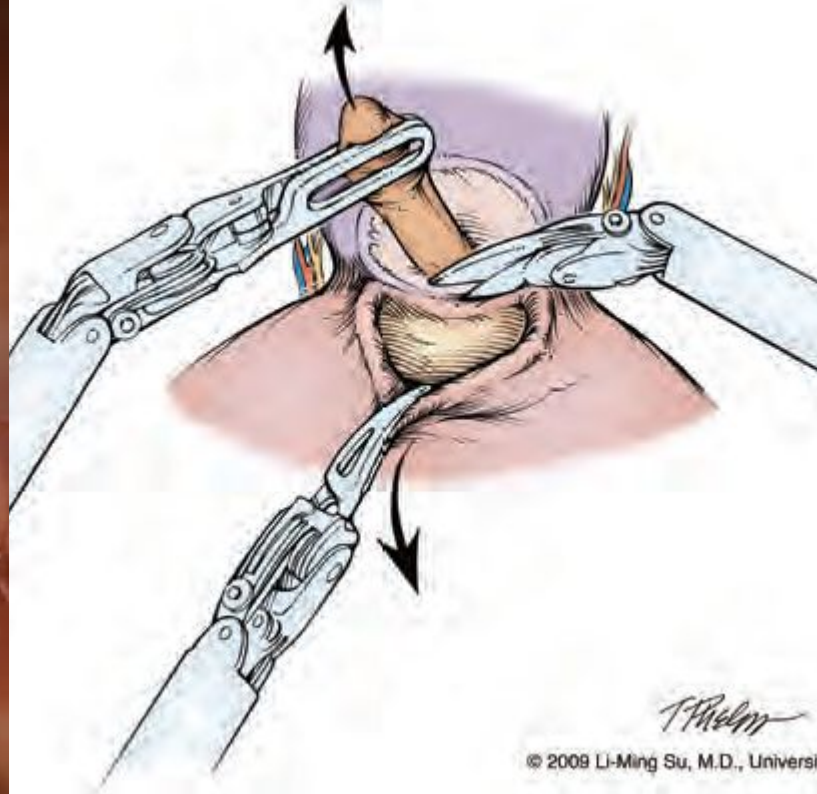

Dissection of the Seminal Vesicles and Vasa Deferentia

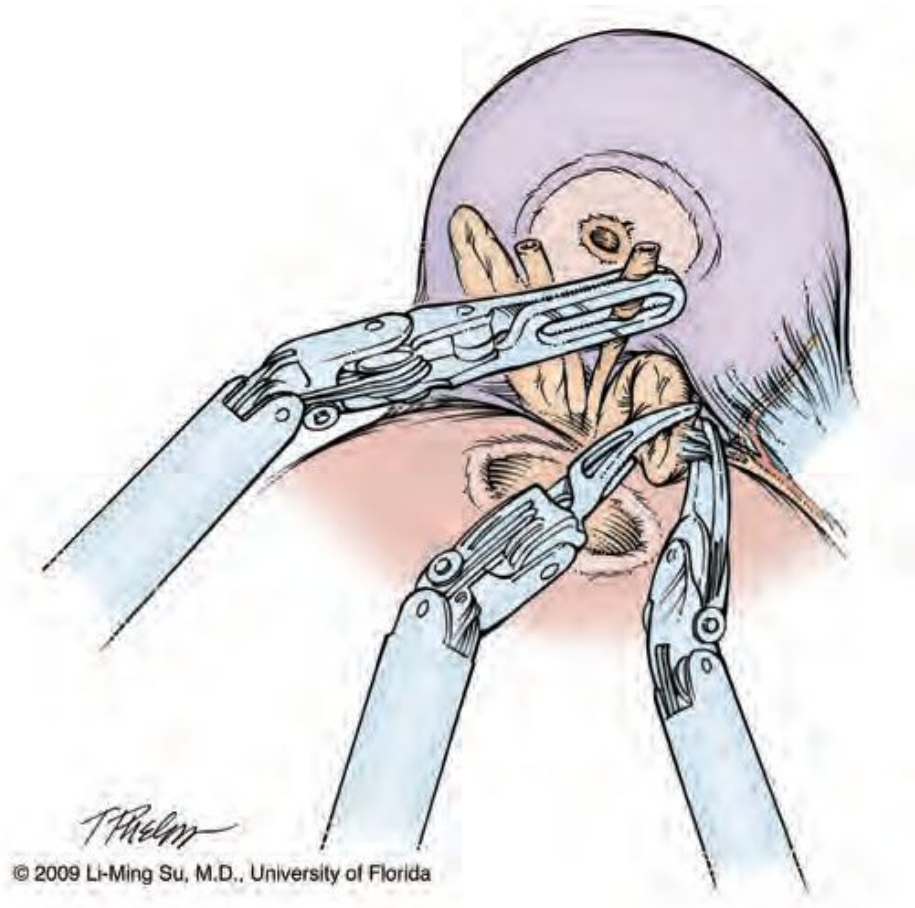

Preservation of the Neurovascular Bundle

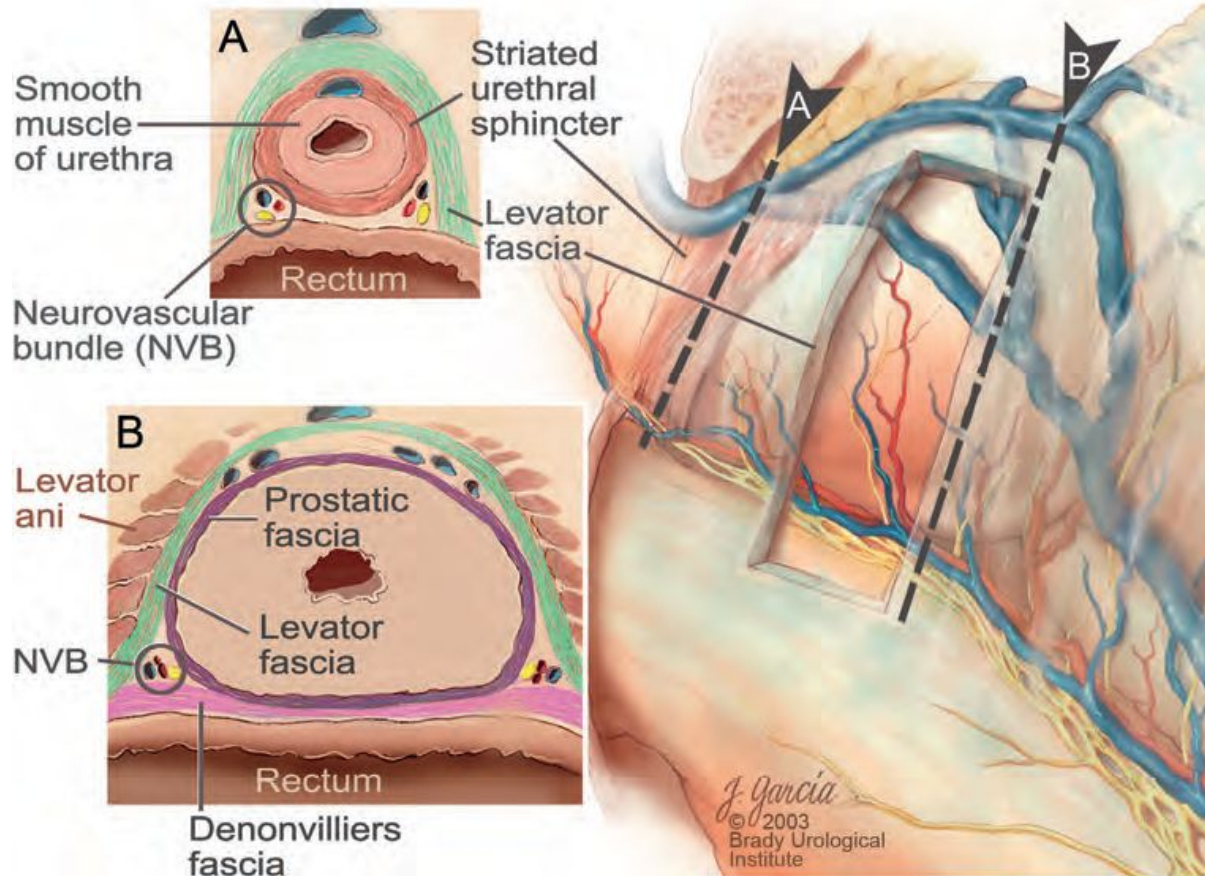

Preservation of the Neurovascular Bundle

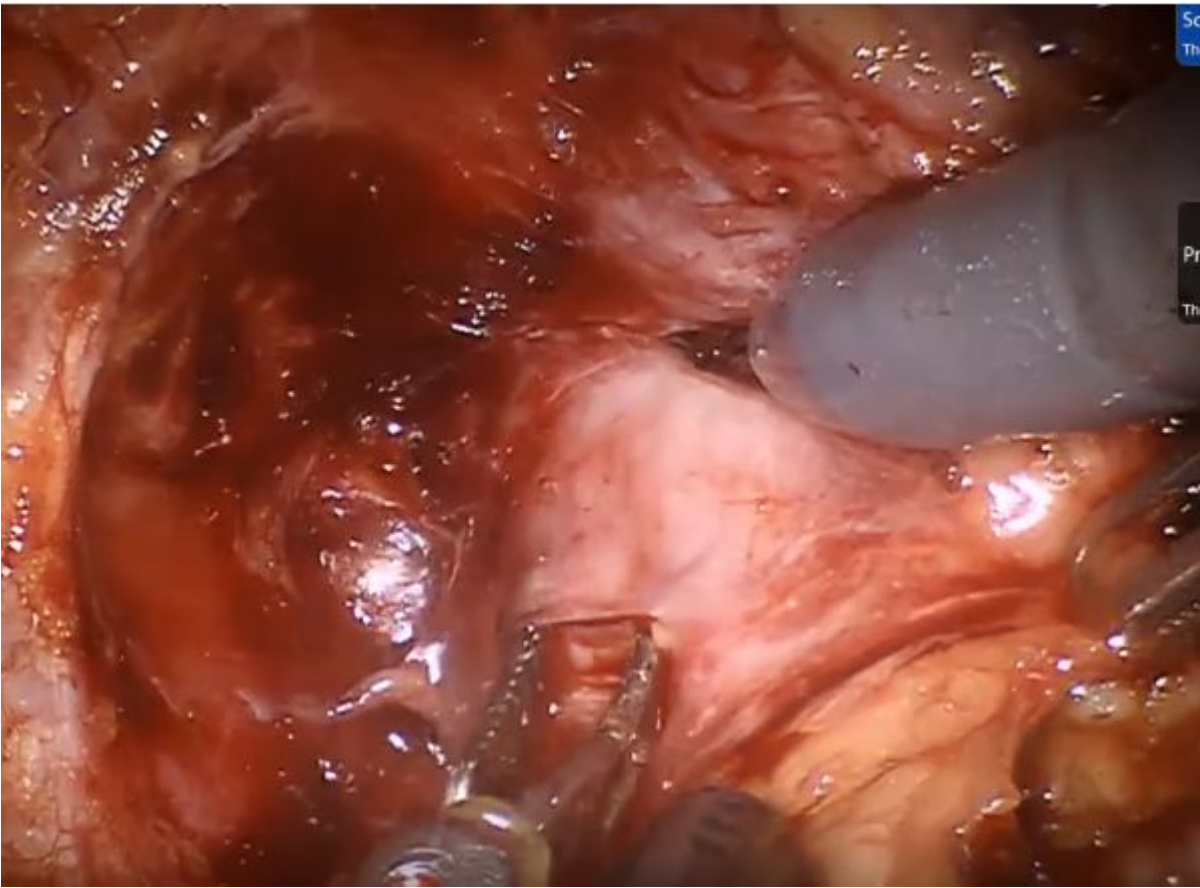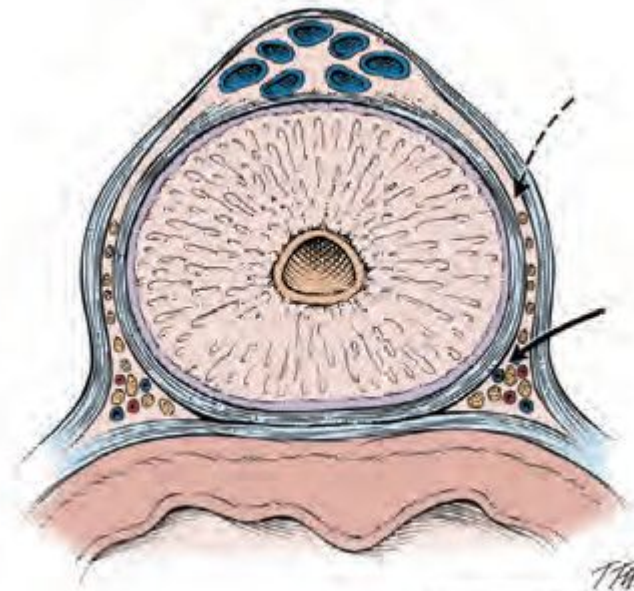

Prostatic Pedicle Control

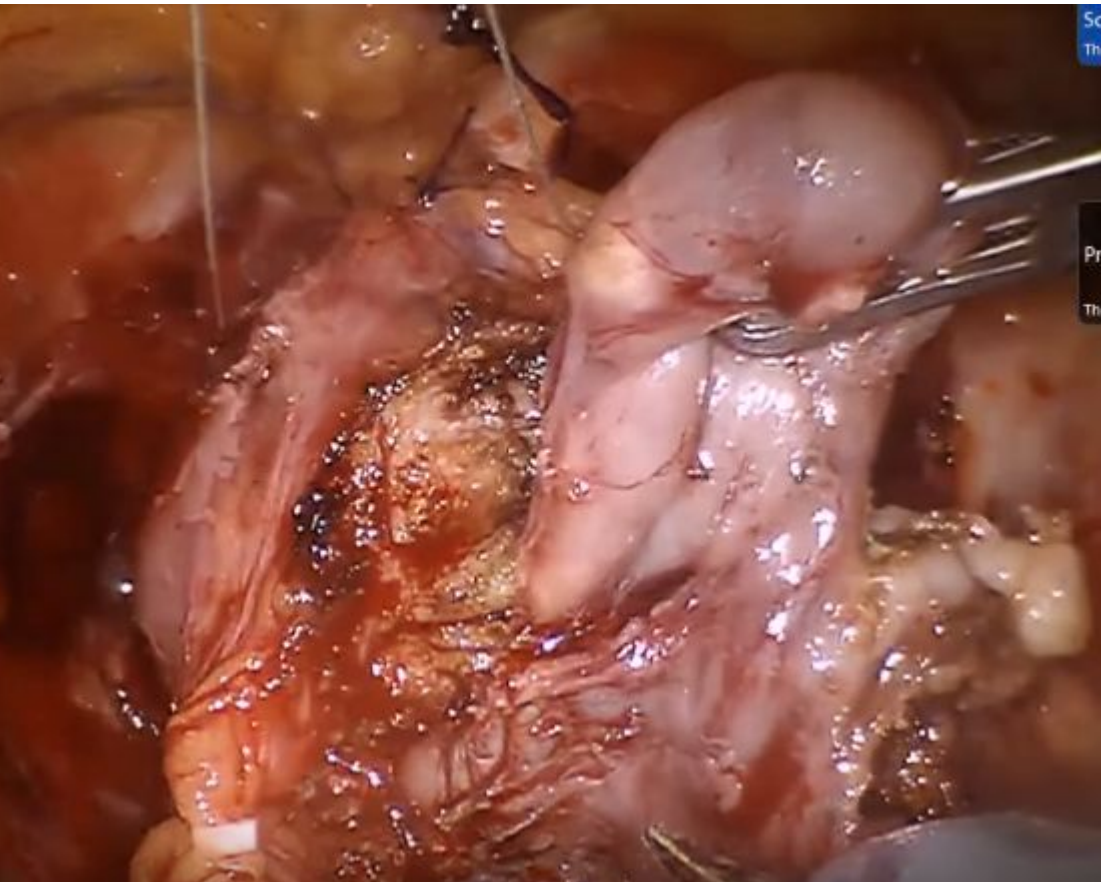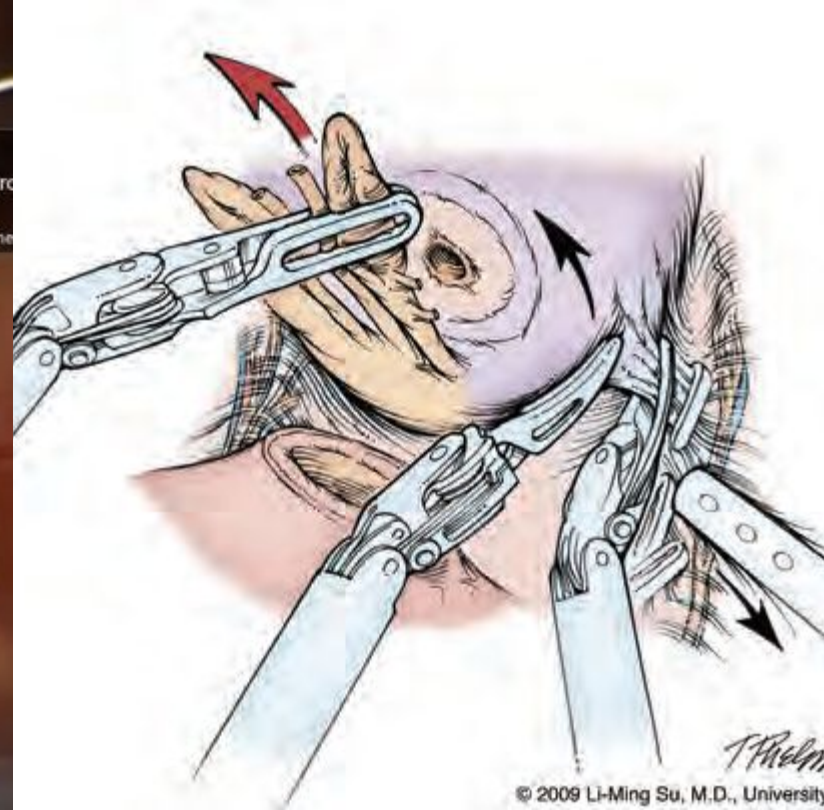

Development of the Plane between the Prostate and Rectum

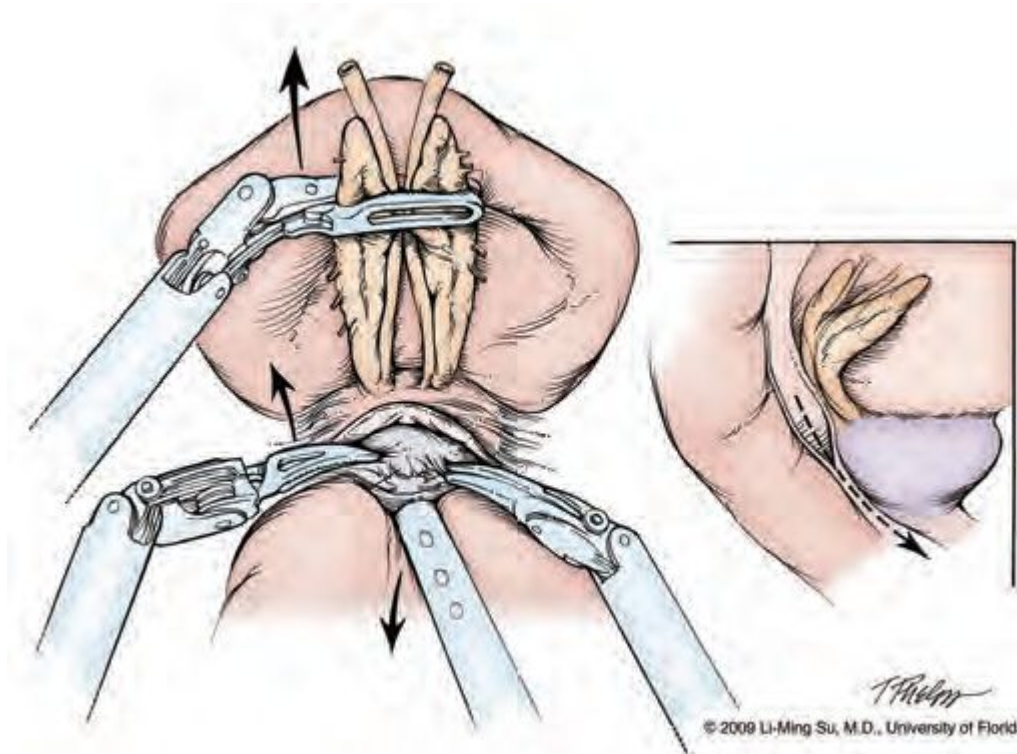

Apical Dissection

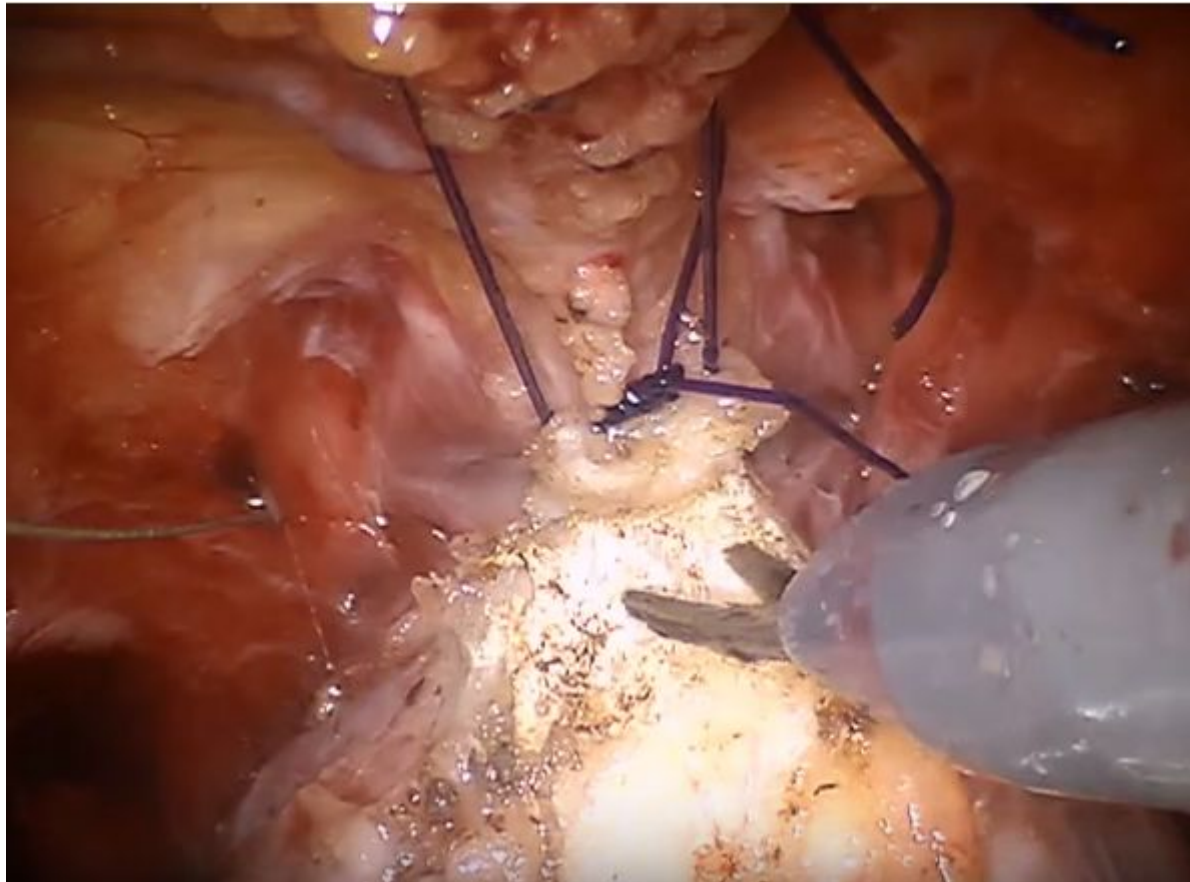

Apical Dissection

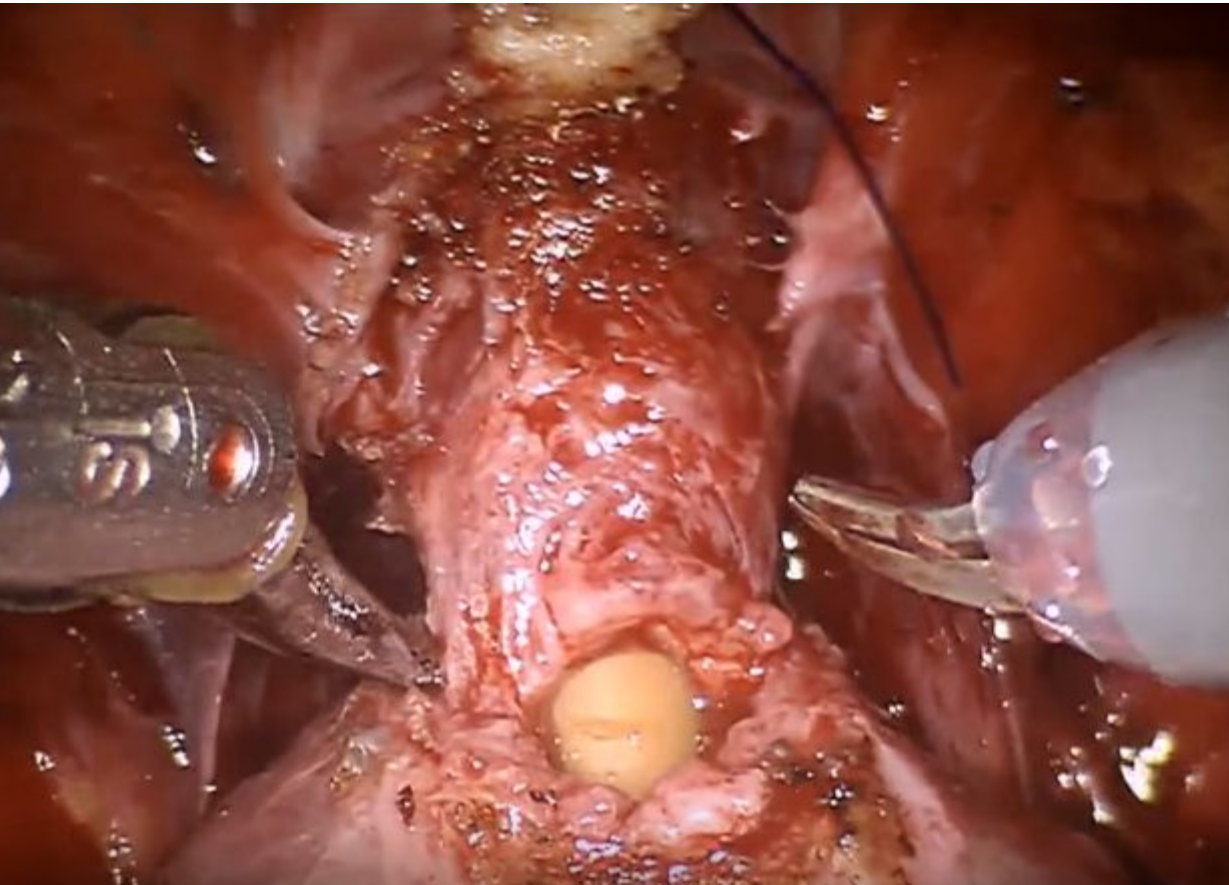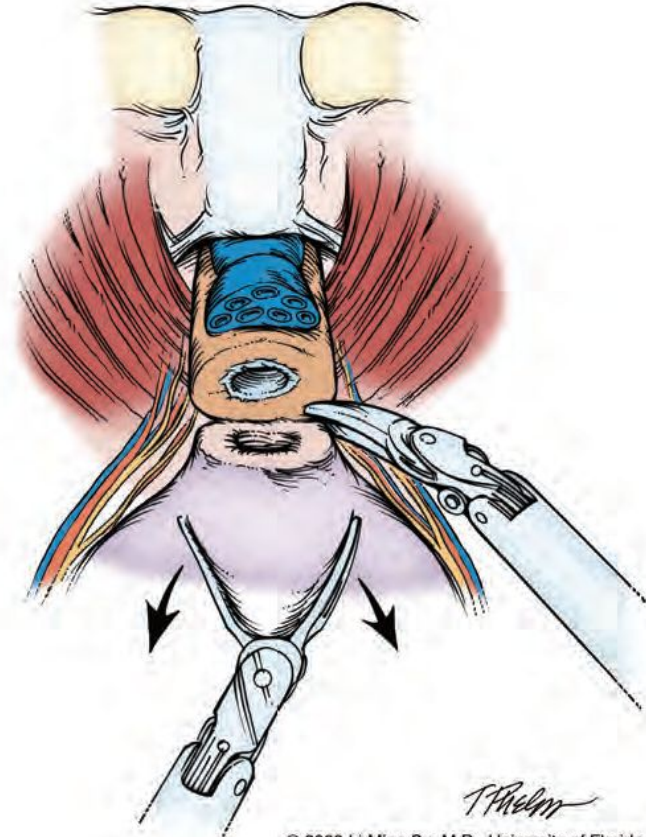

Posterior Support of the Vesicourethral Anastomosis

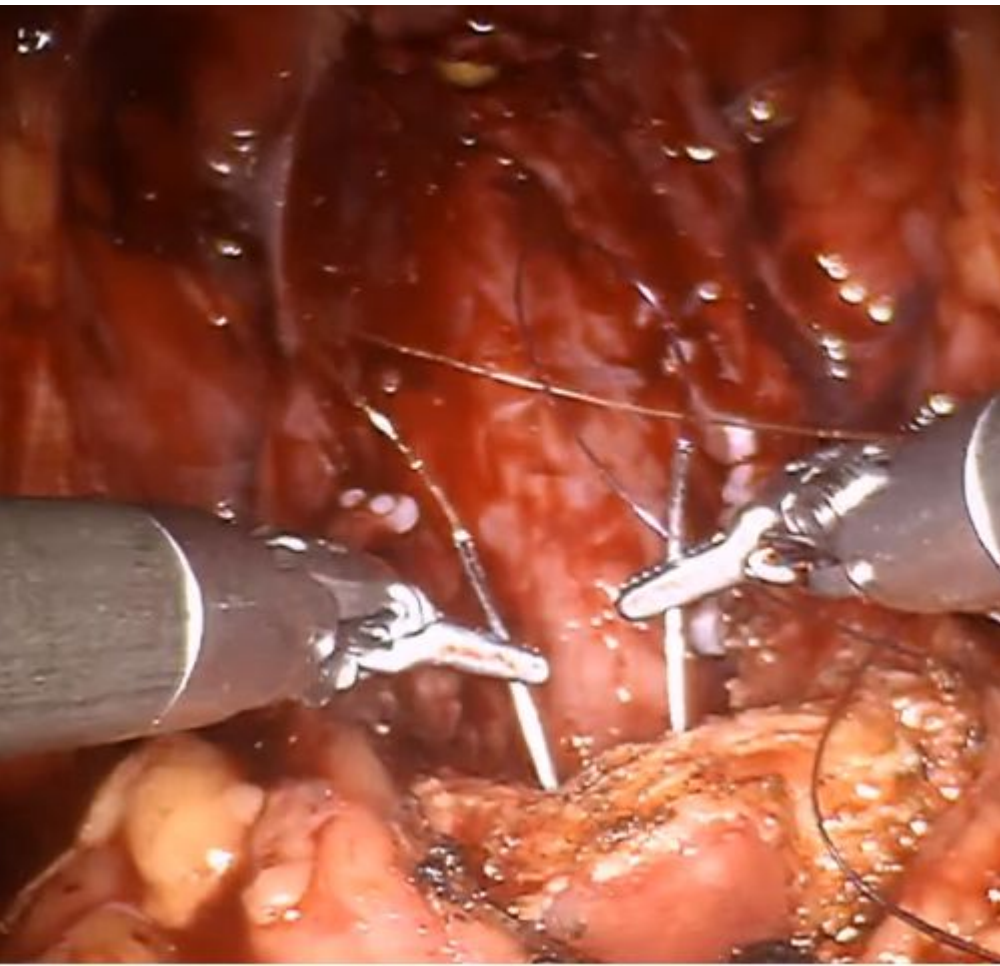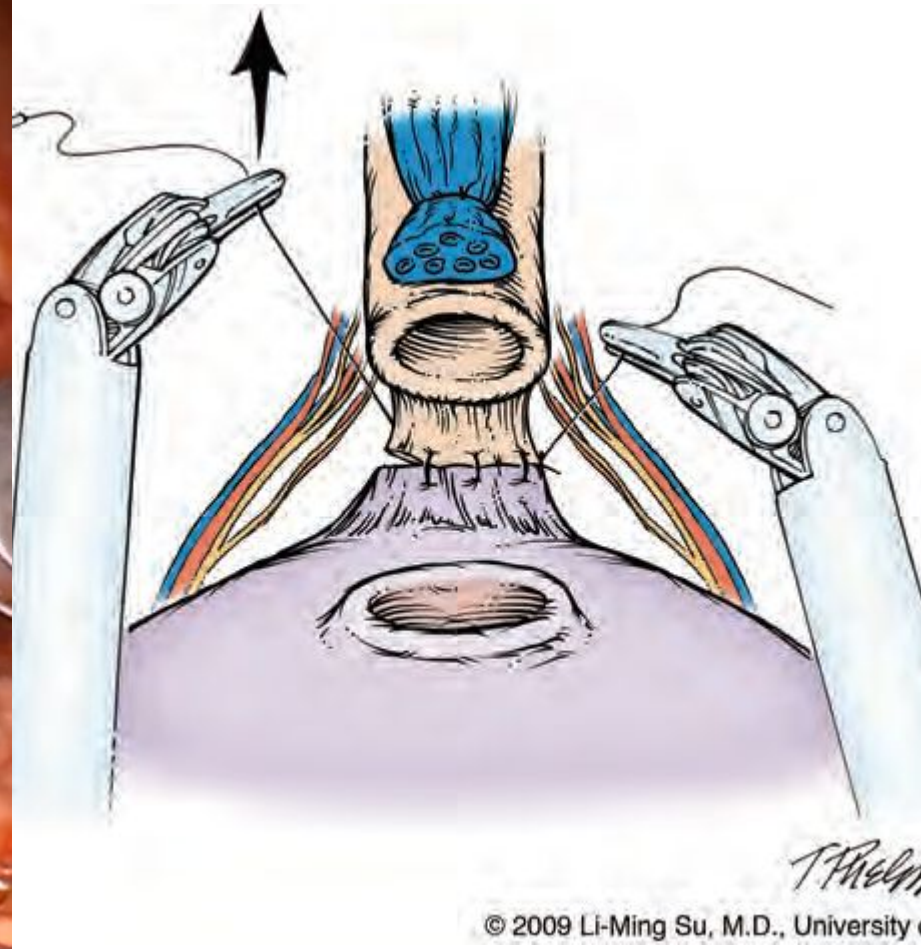

Vesicourethral Anastomosis

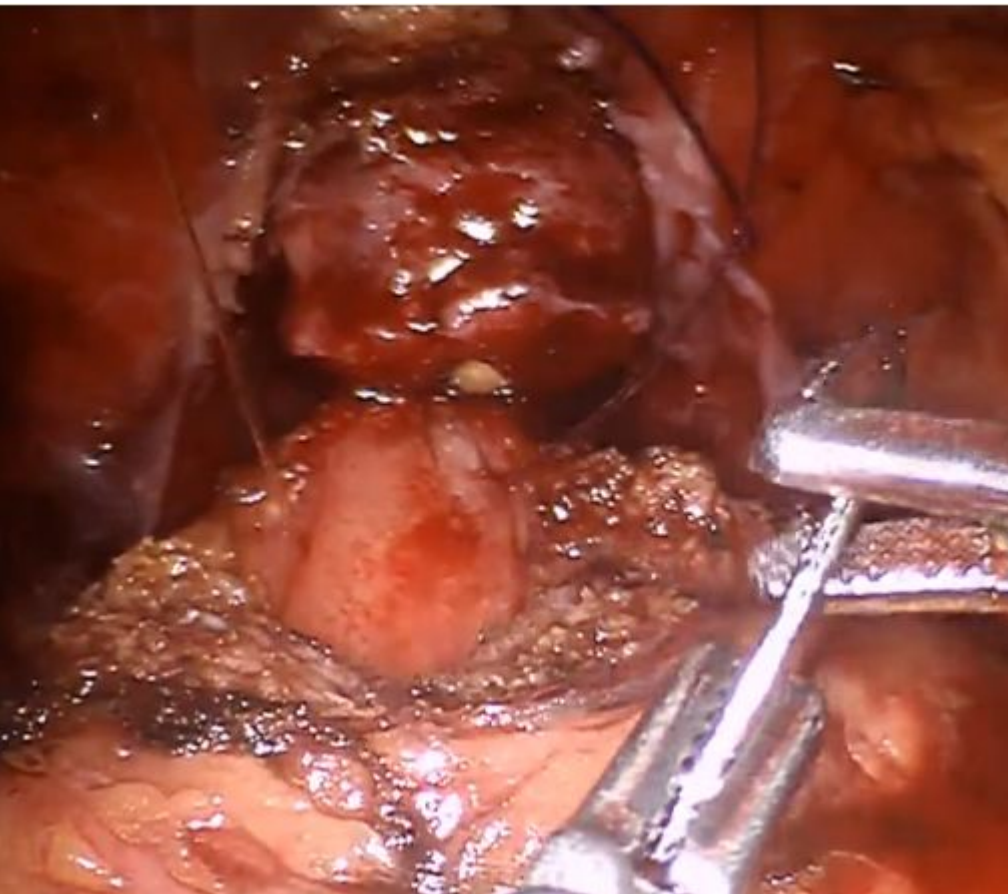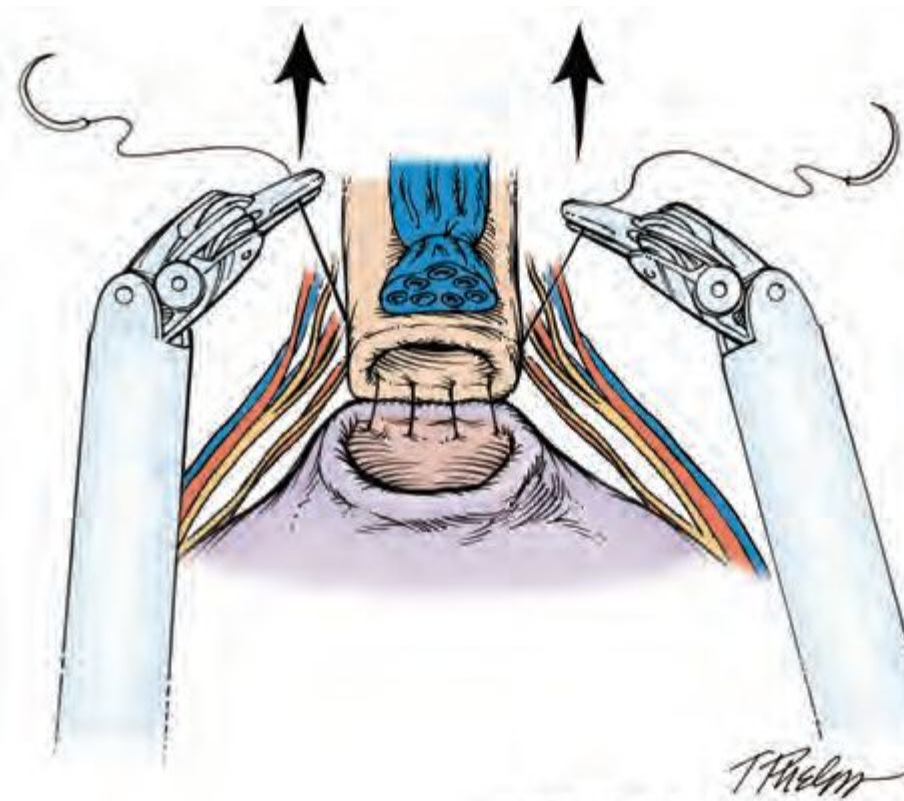

Vesicourethral Anastomosis

